

# Ce que je fais par voie postérieure

*Guillaume Cordier*

*Chirurgie du Sport – Pied et Cheville, Clinique du Sport Bordeaux-Mérignac  
Minimally Invasive Foot and Ankle Society.*



DIU Arthroscopie, 11 mars 2021, Limoges.



# Technique standardisée

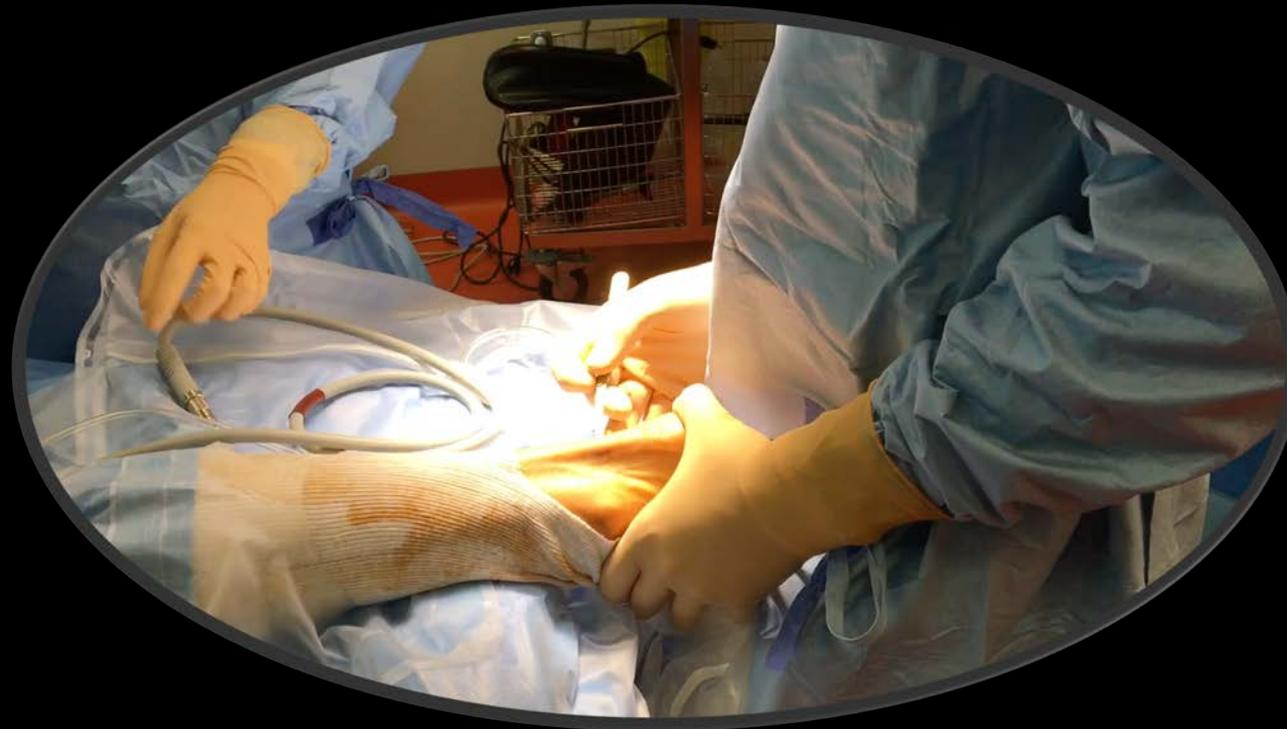

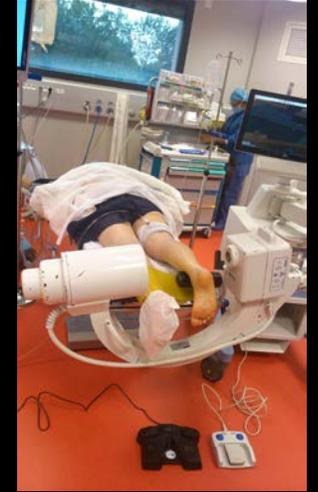

# Technique standardisée



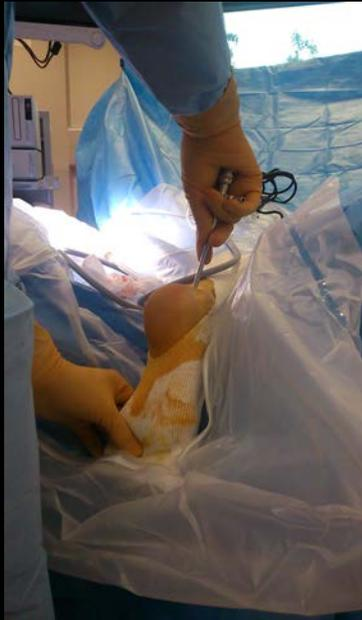

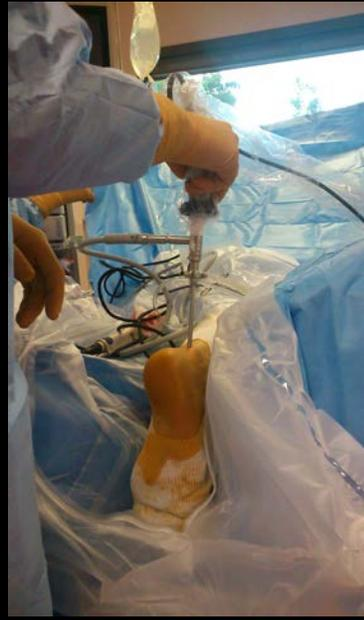

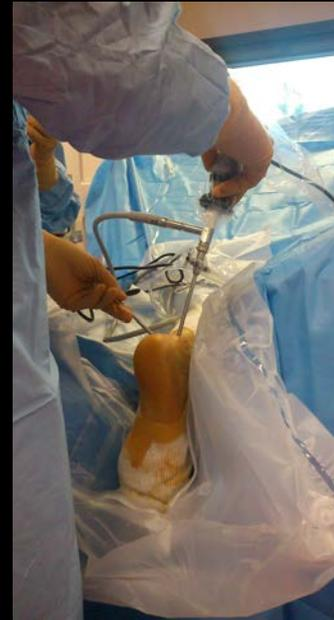

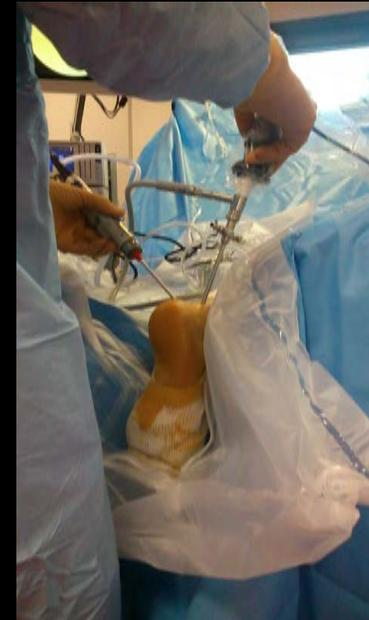

Van Dijk CN, Scholten PE, Krips R.  
A 2-portal endoscopic approach for diagnosis and treatment of posterior ankle pathology.  
(Arthroscopy. 2000; 16:871Y876)

# Conflit postérieur



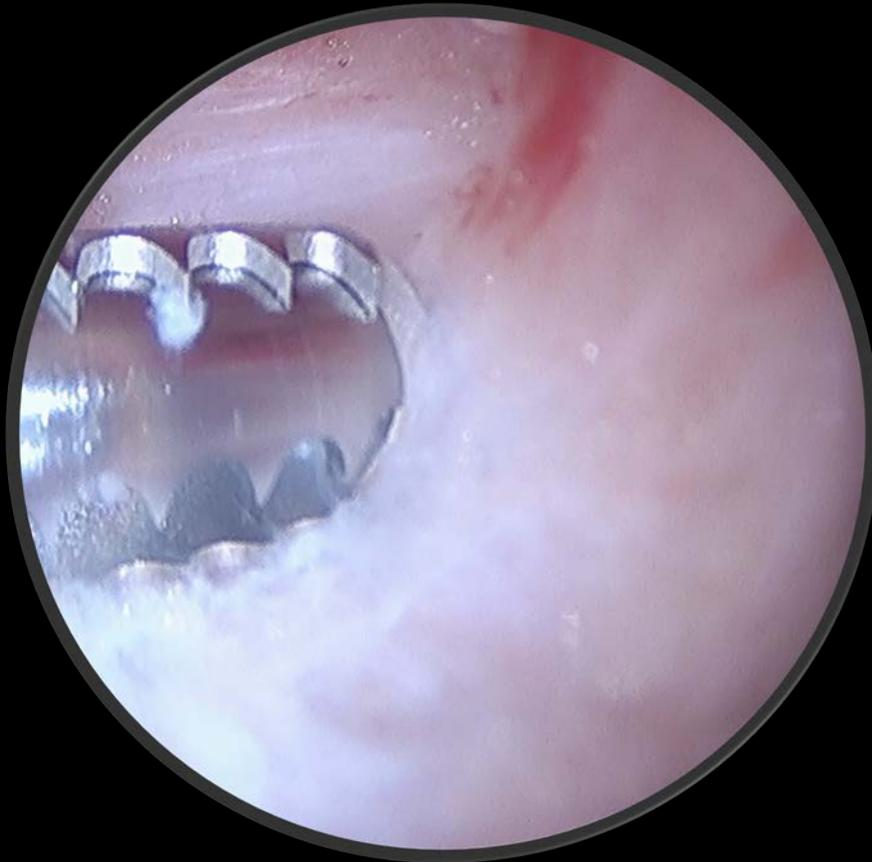

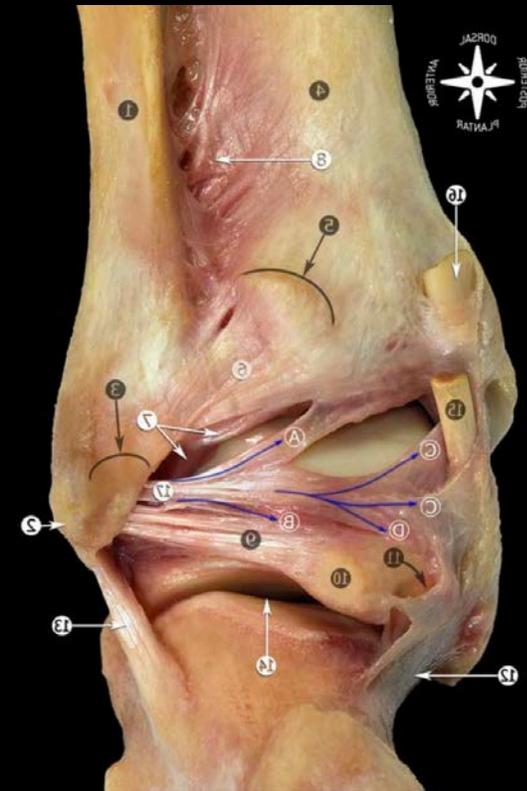

P.Golano

# Corps étranger ostéochondral



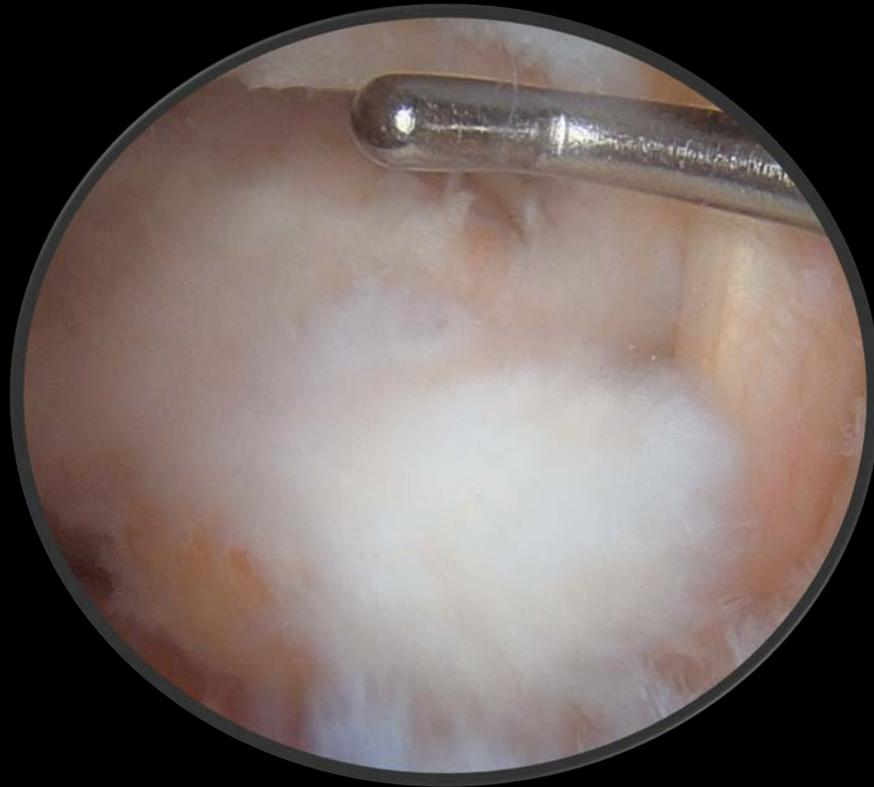

# Corps étranger ostéochondral



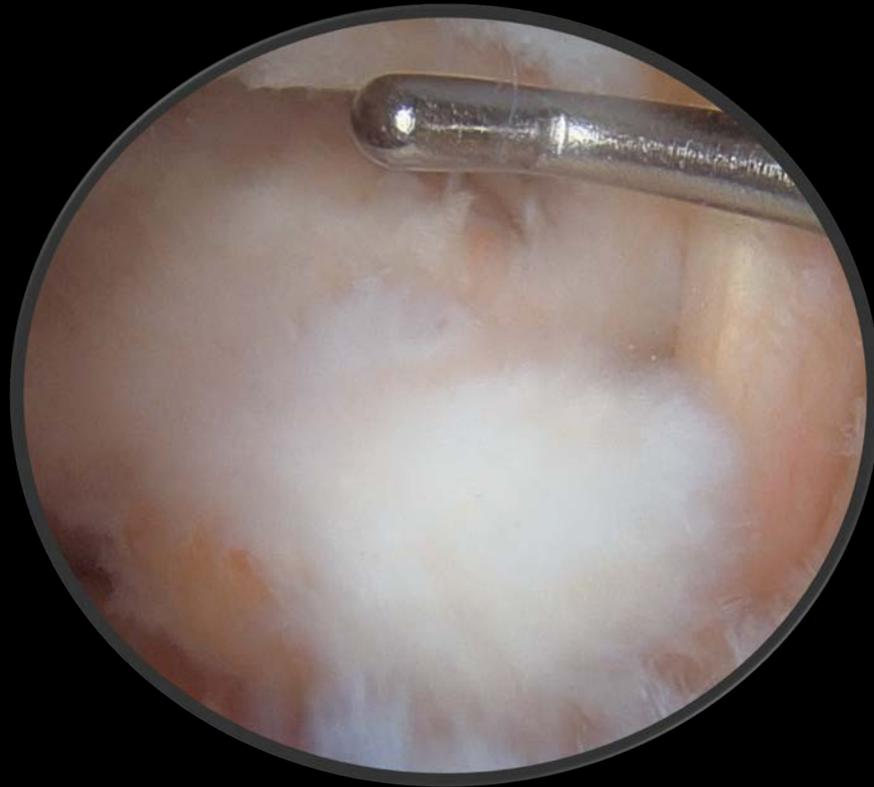

# Arthrodèse sous-talienne



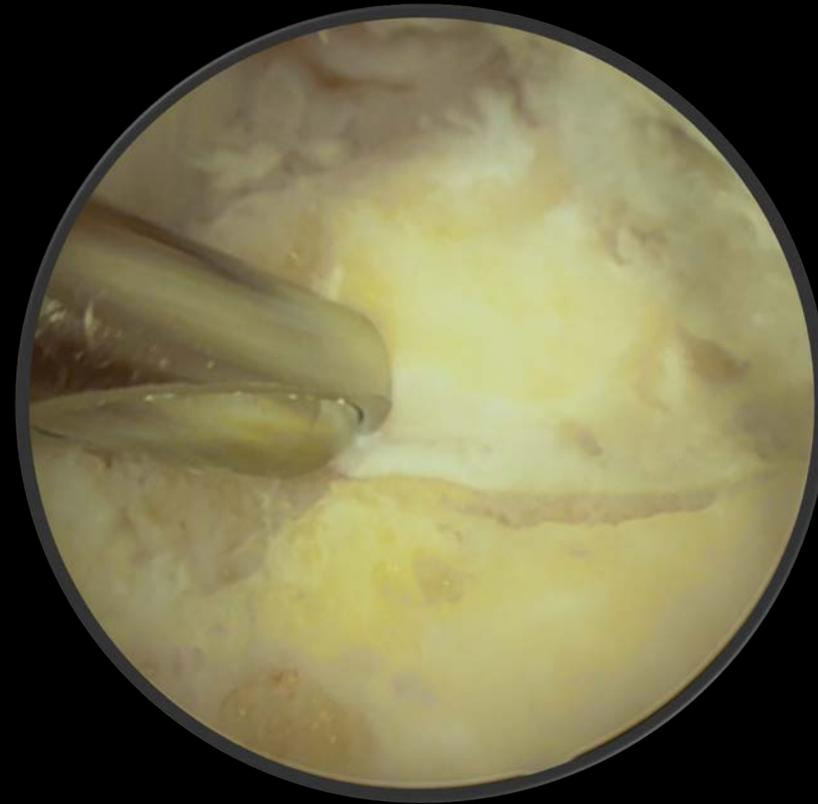

# LODT postérieure



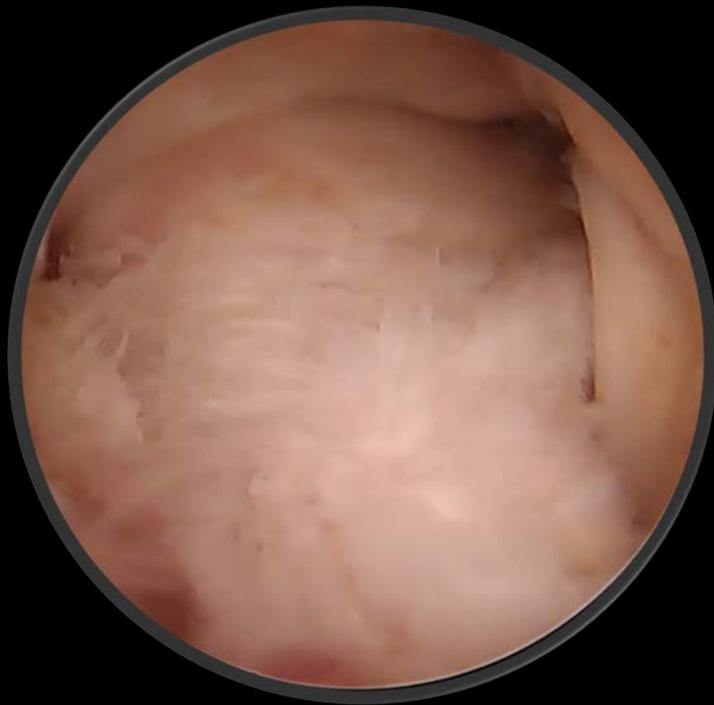

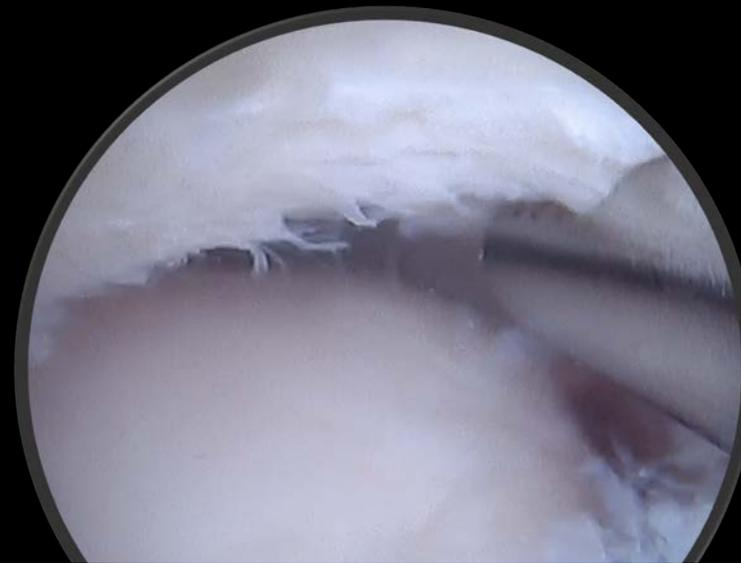

Knee Surg Sports Traumatol Arthrosc  
DOI 10.1007/s00167-014-3057-7

ANKLE

**Lift, drill, fill and fix (LDFE): a new arthroscopic treatment  
for talar osteochondral defects**

G. M. M. J. Kerkhoffs · M. L. Reilingh ·  
R. M. Gerards · P. A. J. de Leeuw

# Transfert FHL



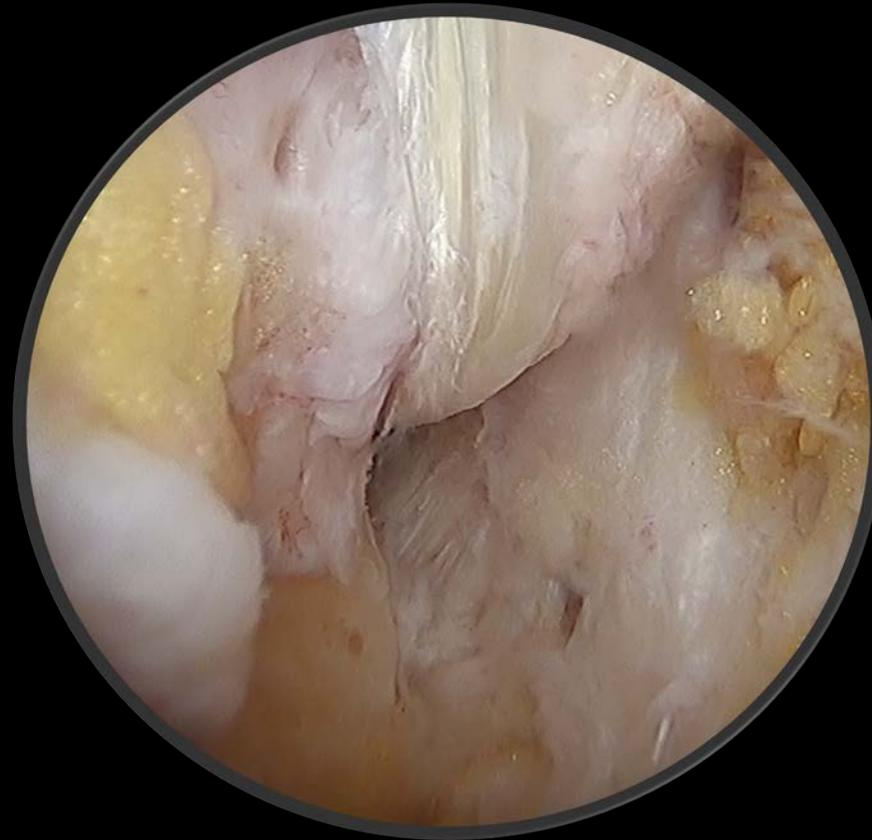

# Syndrome d'haglund



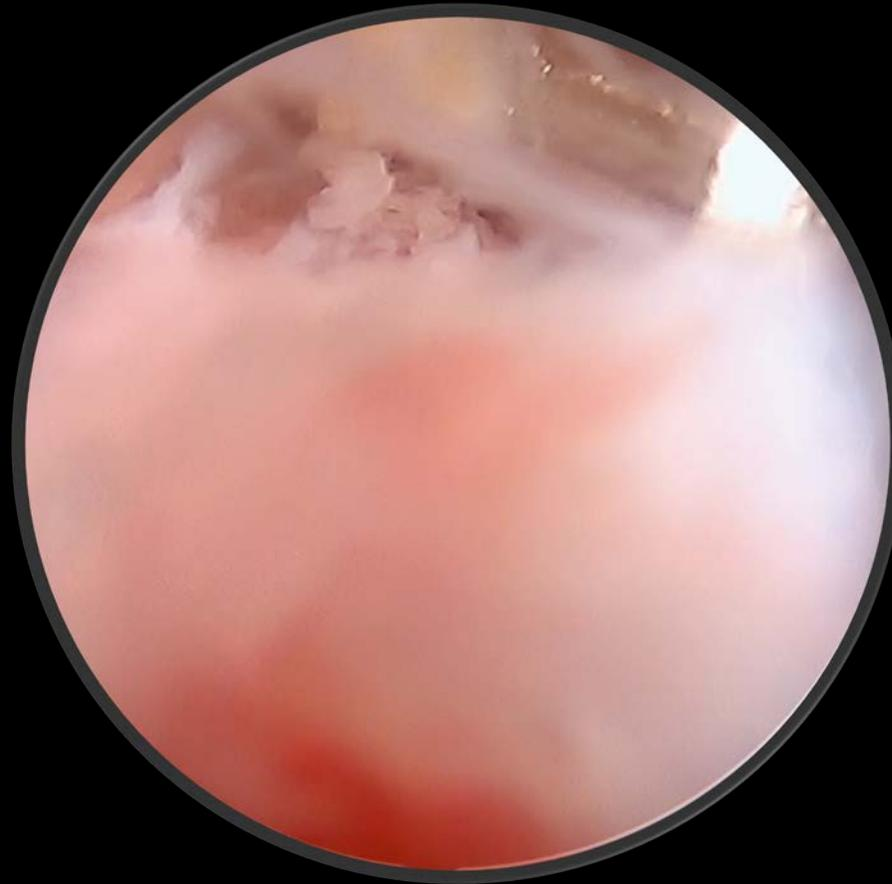

# Enthesopathie calcifiante d'Achille





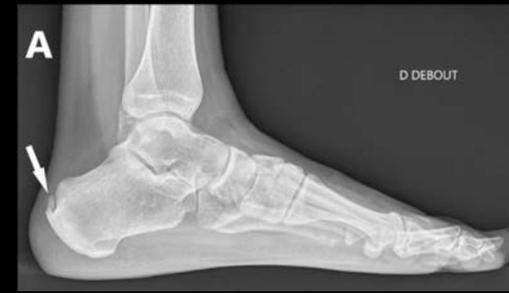

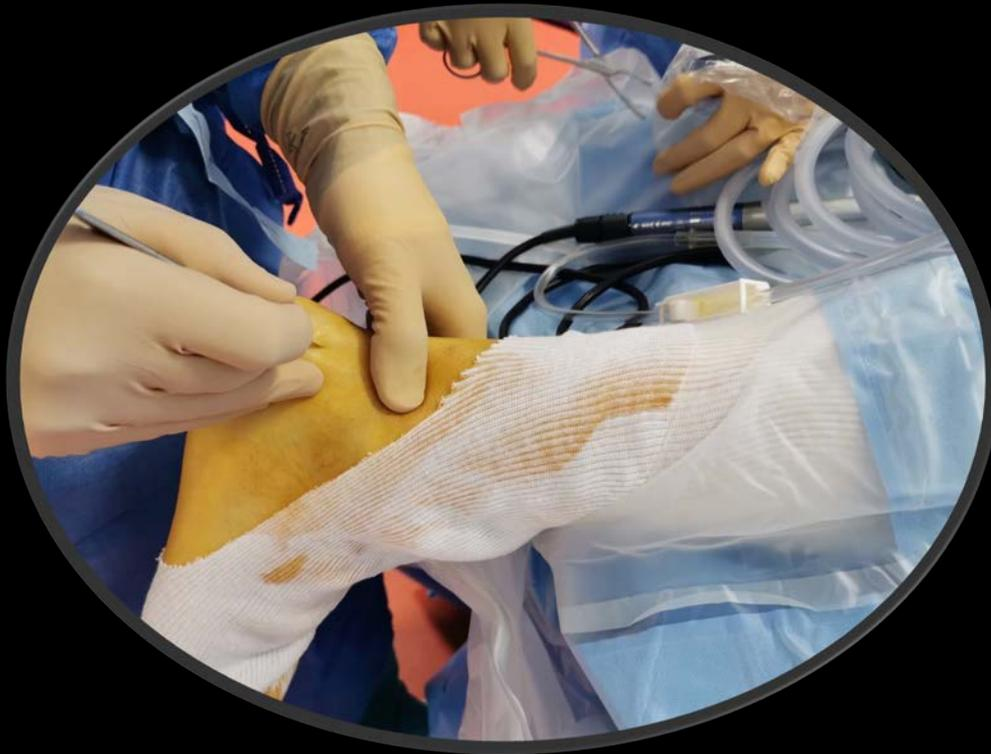

Merci pour votre attention

